## SUPPLEMENTARY MATERIAL

**Supplementary figure 1**. Trends in various indicators before and one month after treatment with mepolizumab in patients with eosinophilic cystitis.



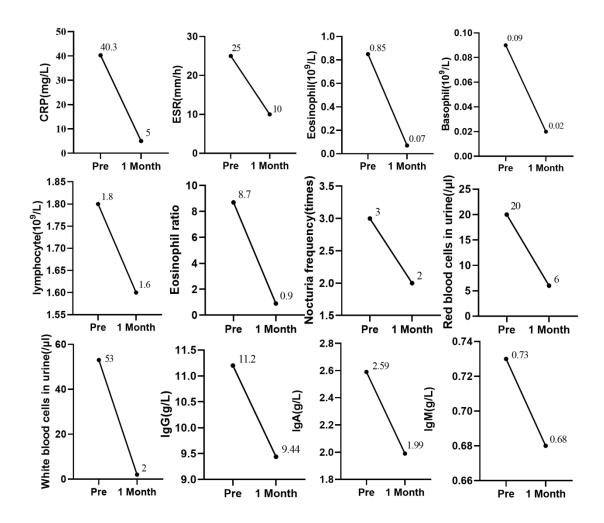

J Investig Allergol Clin Immunol 2024; Vol. 34(4): 277-278 doi: 10.18176/jiaci.0973