## SUPPLEMENTARY MATERIAL

Figure S1. Photograph of the positive IDT with tocilizumab biosimilar 1/1, 1/10 and 1/100. Histamine control was positive.

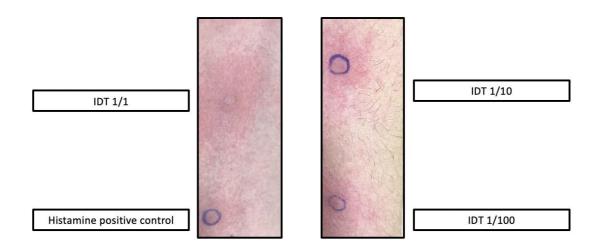

J Investig Allergol Clin Immunol 2025; Vol. 35(1): 68-69 doi: 10.18176/jiaci.1025